

## **UC Irvine**

### **Western Journal of Emergency Medicine: Integrating Emergency Care with Population Health**

#### **Title**

Idiopathic Ventricular Tachycardia: Belhassen Type

#### **Permalink**

<https://escholarship.org/uc/item/1f1071hk>

#### **Journal**

Western Journal of Emergency Medicine: Integrating Emergency Care with Population Health, 11(4)

#### **ISSN**

1936-900X

#### **Authors**

Quimby, Thomas W  
Clark, Ariel A  
Fix, Megan L

#### **Publication Date**

2010

#### **Supplemental Material**

<https://escholarship.org/uc/item/1f1071hk#supplemental>

#### **Copyright Information**

Copyright 2010 by the author(s). This work is made available under the terms of a Creative Commons Attribution-NonCommercial License, available at <https://creativecommons.org/licenses/by-nc/4.0/>

Peer reviewed

## Idiopathic Ventricular Tachycardia: Belhassen Type

Thomas W. Quimby, MD  
Ariel A. Clark, MD  
Megan L. Fix, MD

Maine Medical Center, Department of Emergency Medicine, Portland, ME

Supervising Section Editor: Sean O. Henderson, MD

Submission history: Submitted April 11, 2010; Accepted April 19, 2010.

Reprints available through open access at [http://escholarship.org/uc/uciem\\_westjem](http://escholarship.org/uc/uciem_westjem)

[West J Emerg Med. 2010; 11(4):389-390.]

A healthy 26 year-old G3P2 12 weeks pregnant with twins presented to the emergency department after the abrupt onset of palpitations, dizziness, shortness of breath and chest pain. An initial electrocardiogram demonstrated frequent pre-ventricular contractions, which progressed to runs of sustained ventricular tachycardia (VT) [Figure 1]. Further workup, including blood work, a computed tomography of the chest and an echocardiogram, was negative for electrolyte imbalance, pulmonary embolism and structural heart disease. The arrhythmia was eventually terminated with verapamil, and she was discharged symptom free five days later on oral metoprolol.

Of patients presenting with monomorphic VT, 90% of cases are secondary to structural heart disease, including ischemic heart disease, congenital heart disease, valvular dysfunction and myocardial dysfunction.<sup>1,2</sup> The remaining 10% are referred to as "idiopathic" VT, as they represent VT

in the absence of identifiable structural disease.<sup>1,2</sup> Seventy-five to 90% of idiopathic VT originates in the right ventricle, while the remaining cases represent an ectopic focus within the left ventricle, especially the left posterior fascicle.<sup>1</sup> This rare arrhythmia of the left ventricle was first described as a unique electrophysiologic entity in 1981 by Belhassen et al. Commonly referred to as fascicular or intrafascicular tachycardia, verapamil sensitive VT or Belhassen VT, it is characterized by a right bundle branch block pattern and left axis deviation.<sup>3</sup> Patients are typically young and healthy with their first episode often occurring in adolescence.<sup>2</sup> Attacks may be precipitated by exercise, excitement, and infection.<sup>2</sup> Patients usually present with palpitations, dizziness, fatigue, and shortness of breath but are typically hemodynamically stable.<sup>1,2</sup> The prognosis is excellent and the incidence of syncope and sudden death is rare.<sup>1,2</sup> Intravenous verapamil has proven efficacious for terminating VT in symptomatic



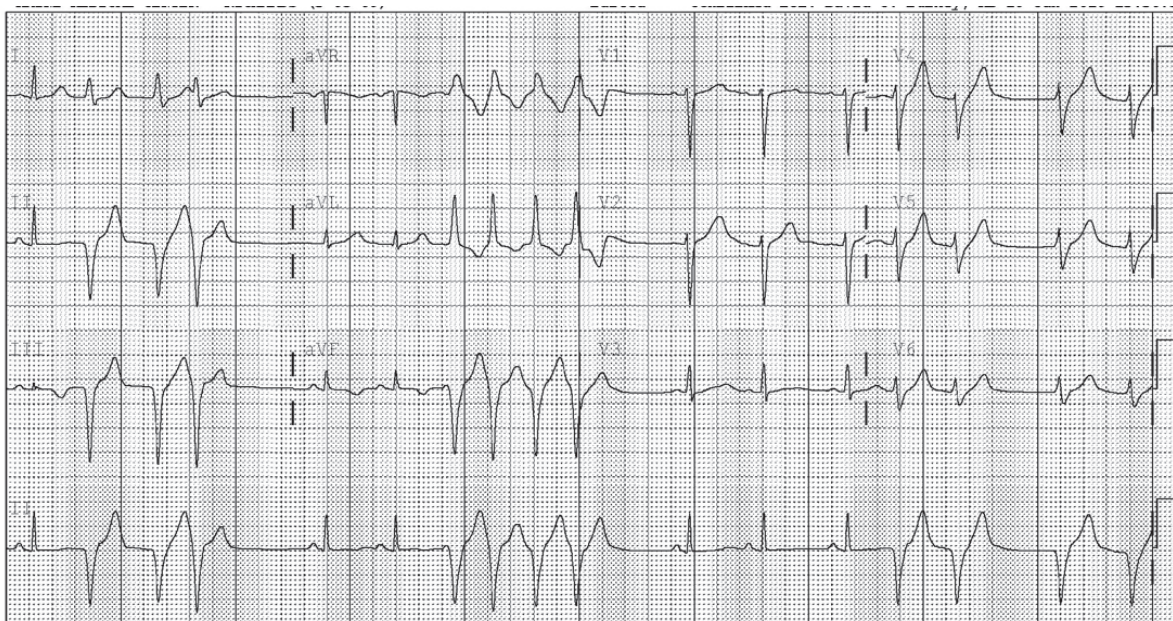

**Figure 1.** Initial electrocardiogram demonstrated frequent pre-ventricular contractions which progressed to runs of sustained ventricular tachycardia.

patients.<sup>3</sup> Patients with recurrent refractory episodes of VT may be referred for radiofrequency ablation.<sup>1,2</sup>

---

*Address for Correspondence:* Megan L. Fix, MD, Maine Medical Center, Department of Emergency Medicine, 47 Bramhall Street, Portland, ME 04102. Email: meganfix@gmail.com.

---

*Conflicts of Interest:* By the *WestJEM* article submission agreement, all authors are required to disclose all affiliations, funding sources, and financial or management relationships that could be perceived as potential sources of bias. The authors disclosed none.

## REFERENCES

1. Chiu C, Sequeira IB. "Diagnosis and Treatment of Idiopathic Ventricular Tachycardia." *AANC Clinical Issues*, 2004; Volume 15, Number 3: 449-61.
2. Topilski I, Glick A, Belhassen B. "Idiopathic Left Ventricular Tachycardia with a Right Bundle Branch Block Morphology and a Left Axis Deviation ("Belhassen type"): Results of Radiofrequency Ablation in 18 Patients. *Isr Med Assoc J*, 2004; 6: 195-200.
3. Belhassen B, Rotmensch HH, Laniado S. "Response of Sustained Recurrent Ventricular Tachycardia to Verapamil." *Br Hear J*, 1981; 46: 679-82.