

UC Irvine

Western Journal of Emergency Medicine: Integrating Emergency Care with Population Health

Title

Chemosis from Trauma

Permalink

<https://escholarship.org/uc/item/5c78r08h>

Journal

Western Journal of Emergency Medicine: Integrating Emergency Care with Population Health, 15(4)

ISSN

1936-900X

Authors

Minckler, Michael Robert
Newell, Cameron
Drummond, Brian

Publication Date

2014

DOI

10.5811/westjem.2014.3.21550

Copyright Information

Copyright 2014 by the author(s). This work is made available under the terms of a Creative Commons Attribution-NonCommercial License, available at <https://creativecommons.org/licenses/by-nc/4.0/>

Peer reviewed

Chemosis from Trauma

Michael R. Minckler, MD
Cameron Newell, MD
Brian Drummond, MD

University of Arizona at South Campus, Department of Emergency Medicine, Tucson, Arizona

Supervising Section Editor: Sean O. Henderson, MD

Submission history: Submitted February 14, 2014; Accepted March 3, 2014

Electronically published May 12, 2014

Full text available through open access at http://escholarship.org/uc/uciem_westjem

DOI: 10.5811/westjem.2014.3.21550

[West J Emerg Med. 2014;15(4):357–358.]

PATIENT PRESENTATION

A 51-year-old male with a history of chronic obstructive pulmonary disease and obstructive sleep apnea presents to the emergency department complaining of 48 hours of progressive right eye pain and swelling after he ran into his dresser while sleep-walking. He does not know which surface of the dresser contacted his eye. He denies changes in visual acuity, flashes, or floaters. He has no other complaints and denies recent illness, fever, chills, nausea, vomiting, diarrhea, chest pain, or shortness of breath. Physical exam reveals inability of the patient to close his eyelids on the right. His cranial nerves are intact. His vision exam is unremarkable.

DISCUSSION

The patient has impressive conjunctival chemosis, which is edema of the conjunctiva (Figure). This constitutes one half of the reactions that make-up conjunctivitis. It is an inflammatory reaction mediated by the release of histamine, serotonin, and bradykinin. Polymorphonuclear cells also migrate into the reaction site.¹

Chemosis is nonspecific finding and is secondary to direct conjunctival endothelial insult. It can result from allergic reaction, bacterial or viral infection, angioedema, or trauma.² When it is disproportionate to other signs of injury after a traumatic mechanism it can indicate scleral rupture, an ophthalmologic emergency. Chemosis is usually generalized; however, in the setting of scleral rupture it may be confined to only one or two quadrants.³ If there is chronic chemosis following a traumatic mechanism the physician must include lymphatic obstruction most likely secondary to obstructing mass on the differential.⁴

Globe rupture was not detected in this patient. He could not close his right eyelid, which can lead to ocular damage. A tarsorrhaphy (partially sewing together the eyelids) was performed to protect the eye. At follow-up the patient's sutures were removed and he was given a pressure patch. By one month this had resolved.



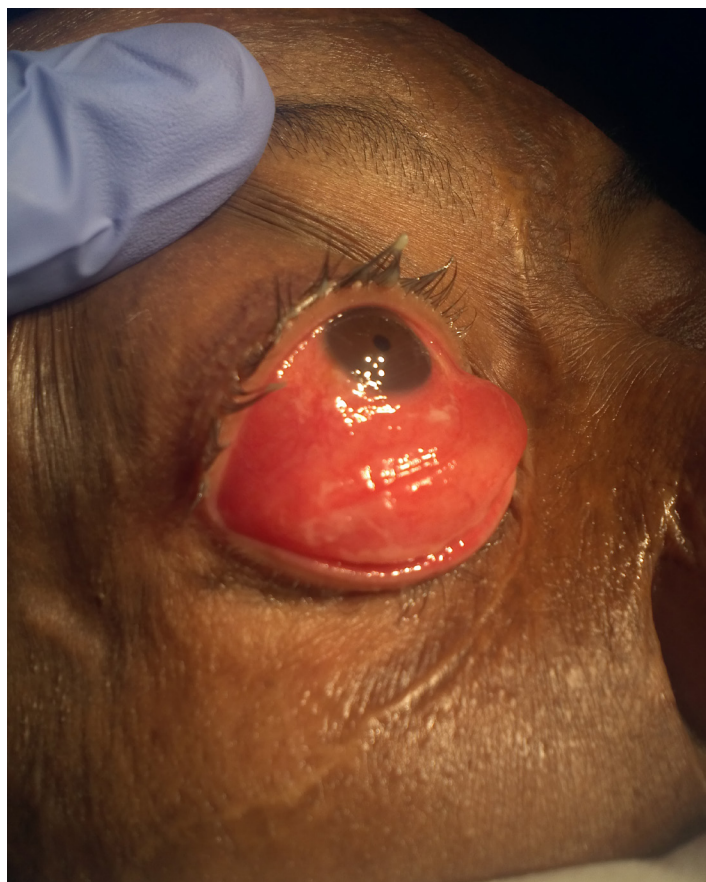

Figure. Chemosis of right eye.

Address for Correspondence: Michael R. Minckler, MD, University of Arizona at South Campus, Address. Email: Mincklermike1@gmail.com

Conflicts of Interest: By the WestJEM article submission agreement, all authors are required to disclose all affiliations, funding sources and financial or management relationships that could be perceived as potential sources of bias. The authors disclosed none.

REFERENCES

1. Peperi HF, Ghuman T, Gill KS, et al. Conjunctiva. In: Tasman W, Jaeger EA, eds. *Duane's Foundations of Clinical Ophthalmology*. 15th ed. Philadelphia, Pa: Lippincott Williams & Wilkins; 2009;1, chap 29.
2. Rubenstein JB, Virasch V. Allergic conjunctivitis. In: Yanoff M, Duker JS, eds. *Ophthalmology*. 3rd ed. St. Louis, Mo: Mosby Elsevier; 2008:chap 4.6-4.7.
3. Crouch jr. ER, Crouch ER. Trauma: ruptures and bleeding. In: *Duane's Foundations of Clinical Ophthalmology*. 15th ed. Philadelphia, Pa: Lippincott Williams & Wilkins; 2009;4, chap 61.
4. Meyer, DR. Orbital fractures. In: Tasman W, Jaeger EA, eds. *Duane's Foundations of Clinical Ophthalmology*. 15th ed. Philadelphia, Pa: Lippincott Williams & Wilkins; 2009;2, chap 48.