# **UC Irvine**

Western Journal of Emergency Medicine: Integrating Emergency Care with Population Health

### **Title**

Torus Mandibularis

#### **Permalink**

https://escholarship.org/uc/item/85w8k70z

### **Journal**

Western Journal of Emergency Medicine: Integrating Emergency Care with Population Health, 11(5)

### **ISSN**

1936-900X

### **Authors**

Unterman, Sarah Fitzpatrick, Margaret

### **Publication Date**

2010

## **Supplemental Material**

https://escholarship.org/uc/item/85w8k70z#supplemental

## **Copyright Information**

Copyright 2010 by the author(s). This work is made available under the terms of a Creative Commons Attribution-NonCommercial License, available at <a href="https://creativecommons.org/licenses/by-nc/4.0/">https://creativecommons.org/licenses/by-nc/4.0/</a>

Peer reviewed

# **Torus Mandibularis**

Sarah Unterman, MD Margaret Fitzpatrick, MD Jesse Brown VA Medical Center, Chicago, IL Northwestern University Feinberg School of Medicine, Chicago, IL

Supervising Section Editor: Sean Henderson MD

Submission history: Submitted July 9 2010; Accepted August 9 2010

Reprints available through open access at http://escholarship.org/uc/uciem westjem

[West J Emerg Med. 2010; 11(5):520.]

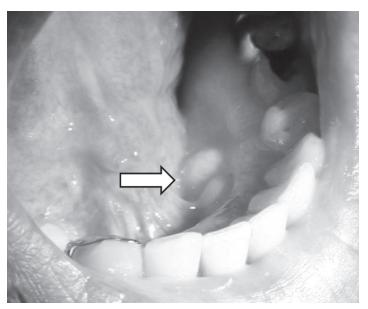

**Figure.** Two sublingual bony protuberences. Used with permission of Sarah Unterman, MD, Jesse Brown VA Medical Center, Section of Emergency Medicine, Chicago, IL.

A 61-year-old man with a history of diabetes, hypertension, hyperlipidemia and polysubstance abuse presented to the emergency department complaining of bony growths on his lower jaw. He had noticed these growths intermittently in the past. He reported pain only when his dentures were in place and food lodged against the growths. The patient denied ulceration, bleeding and drainage. He reported good compliance with dental care. On exam he had sublingual bony-appearing growths covered in normal oral mucosa. There was no lymphadenopathy. The growths were nontender and without discharge or fluctuance.

Torus mandibularis is a bony sublingual protuberance, typically near the canine and premolar teeth. The etiology of tori is unclear. Possible causes include masticatory

hyperfunction, continued bone growth, genetic factors and environmental factors such as diet.<sup>1,2</sup> The prevalence of tori has been estimated from 12.3% to 26.9% with an average age of onset typically in the fourth decade of life, and an increased prevalence in males.<sup>2</sup>

Tori tend to grow gradually, are usually nodular, and the majority remain less than 2mm in size.<sup>2</sup> They may be either unilateral or bilateral and singular or multiple.<sup>2</sup> Tori are usually asymptomatic, but patients may present with ill-fitting dental prostheses, mucosal ulceration or concern regarding oral cancer.<sup>2</sup> While it is usually unnecessary to remove tori, the most common reason for removal is interference with a dental prosthesis.<sup>2</sup> One case report describes a patient with large bilateral torus mandibularis resulting in intubation difficulty.<sup>3</sup>

Address for Correspondence: Sarah Unterman, MD Jesse Brown VA Medical Center, 820 S. Damen Chicago, IL 60612

Conflicts of Interest: By the WestJEM article submission agreement, all authors are required to disclose all affiliations, funding sources and financial or management relationships that could be perceived as potential sources of bias.

#### **REFERENCES**

- Jainkittivong A, Langlais RP. Buccal and palatal exostoses: Prevalence and concurrence with tori. Oral Surg Oral Med Oral Pathol Oral Radiol Endod. 2000;90:48-53.
- Garcia-Garcia AS, Martinez-Gonzalez JM, Gomez-Font R, et al. Current status of the torus palatines and torus mandibularis. Medicina Oral, Patologia Oral, y Cirugia Oral. 2010 Mar 1;15(2):353-60
- Durrani MA, Barwise JA. Difficult Endotracheal Intubation Associated with Torus Mandibularis. Anesth and Analg. 2000 Mar;90(3):757-9.