

## **UC Irvine**

### **Western Journal of Emergency Medicine: Integrating Emergency Care with Population Health**

#### **Title**

Bullosis Diabeticorum

#### **Permalink**

<https://escholarship.org/uc/item/98p865ts>

#### **Journal**

Western Journal of Emergency Medicine: Integrating Emergency Care with Population Health, 17(2)

#### **ISSN**

1936-900X

#### **Authors**

Michael, Meina J.  
Mefford, Jason M.  
Lahham, Shadi  
et al.

#### **Publication Date**

2016

#### **DOI**

10.5811/westjem.2016.1.29710

#### **Copyright Information**

Copyright 2016 by the author(s). This work is made available under the terms of a Creative Commons Attribution License, available at <https://creativecommons.org/licenses/by/4.0/>

Peer reviewed

## Bullosis Diabeticorum

Meina J. Michael, BS\*  
Jason M. Mefford, MD†  
Shadi Lahham, MD, MS†  
Carrie E. Chandwani, MD†

\*The George Washington University School of Medicine and Health Sciences,  
Washington, DC  
†University of California Irvine Medical Center, Department of Emergency Medicine,  
Orange, California

Section Editor: Rick A. McPheeters, DO

Submission history: Submitted January 6, 2016; Accepted January 13, 2016

Electronically published March 2, 2016

Full text available through open access at [http://escholarship.org/uc/uciem\\_westjem](http://escholarship.org/uc/uciem_westjem)

DOI: 10.5811/westjem.2016.1.29710

[West J Emerg Med. 2016;17(2):188.]

### CASE

A 63-year-old female with insulin-dependent type II diabetes mellitus and end-stage renal disease presented to the emergency department with spontaneous blistering to the tips of her left index and middle fingers. The blisters had gradually become tense and mildly painful over the preceding 10 days. She denied burn injury, trauma, fever, or new medications. On physical exam, the patient was noted to have a tense, nontender bullae on the pad of the left middle finger, and a collapsed, hemorrhagic bullae on the left index finger. There were no signs of inflammation or infection. A radiograph of the left hand, complete blood count, and basic metabolic panel were unremarkable. The diagnosis of bullosis diabeticorum was made, and supported by a consulting endocrinologist.

### DISCUSSION

Bullosis diabeticorum is a rare cutaneous complication in those with diabetes mellitus. The condition was first recognized in 1930, and the name coined in 1967. It usually arises in those with

longstanding diabetes, and affects 0.5% of the diabetic population in the U.S. in a 2:1 male-to-female ratio.<sup>1</sup> It erupts spontaneously mainly on acral surfaces of the upper and lower extremities, but may also involve the trunk. The exact etiology is not fully known, but thought to involve poor vascular supply and increased venous pressure that leads to splitting of the dermal-epidermal junction at the level of the lamina lucida.<sup>2</sup> It has not been shown to be related to level of glycemic control. These lesions may be confused with a burn injury; however, they only require supportive management and usually heal without intervention in 2-6 weeks, though affected areas should be monitored for secondary infection.<sup>3</sup>

*Address for Correspondence:* Carrie E. Chandwani, MD, University of California, Irvine, Department of Emergency Medicine, 333 The City Boulevard West, Suite 640, Orange, CA 92868. Email: [chandwa@uci.edu](mailto:chandwa@uci.edu).

*Conflicts of Interest:* By the WestJEM article submission agreement, all authors are required to disclose all affiliations, funding sources and financial or management relationships that could be perceived as potential sources of bias. The authors disclosed none.

*Copyright:* © 2016 Michael et al. This is an open access article distributed in accordance with the terms of the Creative Commons Attribution (CC BY 4.0) License. See: <http://creativecommons.org/licenses/by/4.0/>

### REFERENCES

1. Ghosh SK, Bandyopadhyay D, Chatterjee G. Bullosis diabeticorum: A distinctive blistering eruption in diabetes mellitus. *Int J Diabetes Dev Ctries.* 2009;29(1):41-2.
2. Basarab T, Munn S, McGrath J, et al. Bullosis diabeticorum. A case report and literature review. *Clin Exp Dermatol.* 1995;20(3):218-20.
3. Zhang A, Garret M, Miller S. Bullosis diabeticorum: case report and review. *N Z Med J.* 2013;126(1371):91-4.



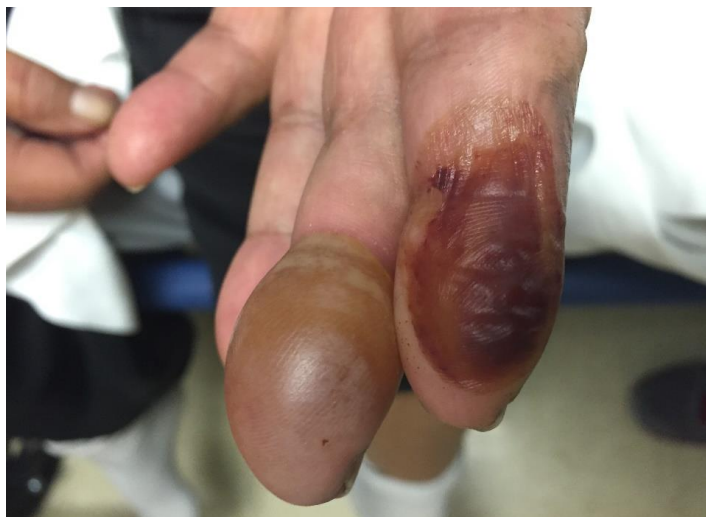

**Figure.** Bullosis diabeticorum of the fingertips.